



J GIRON P FAJADET

F 33 ans

2 pneumopathies « lourdes » du même côté D ...

TDM actuelle et celle TDM d' AO UT (1^{er} épisode)



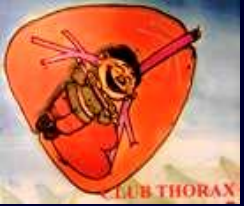

RT

actuelle





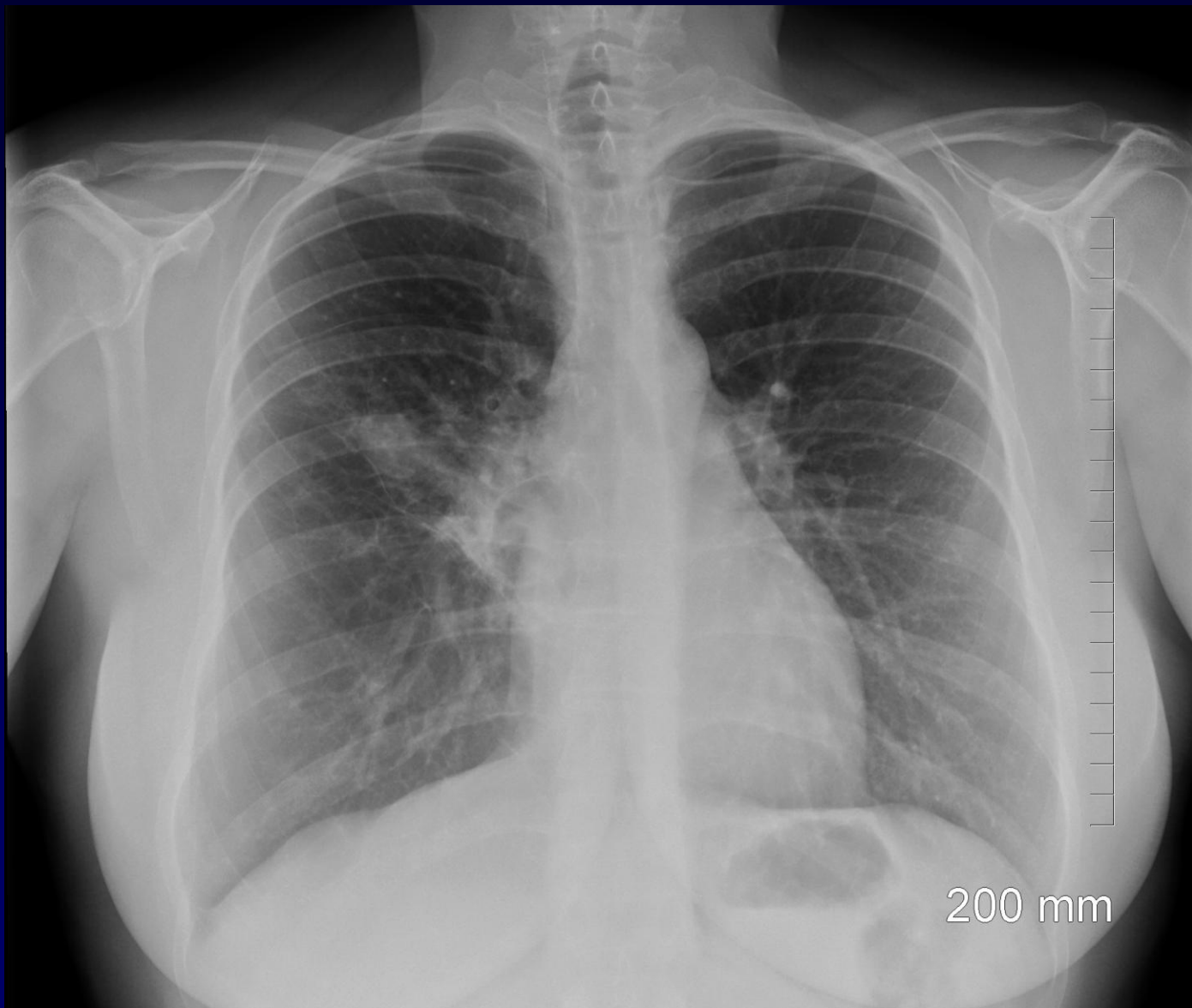

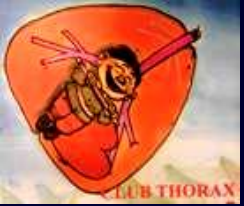

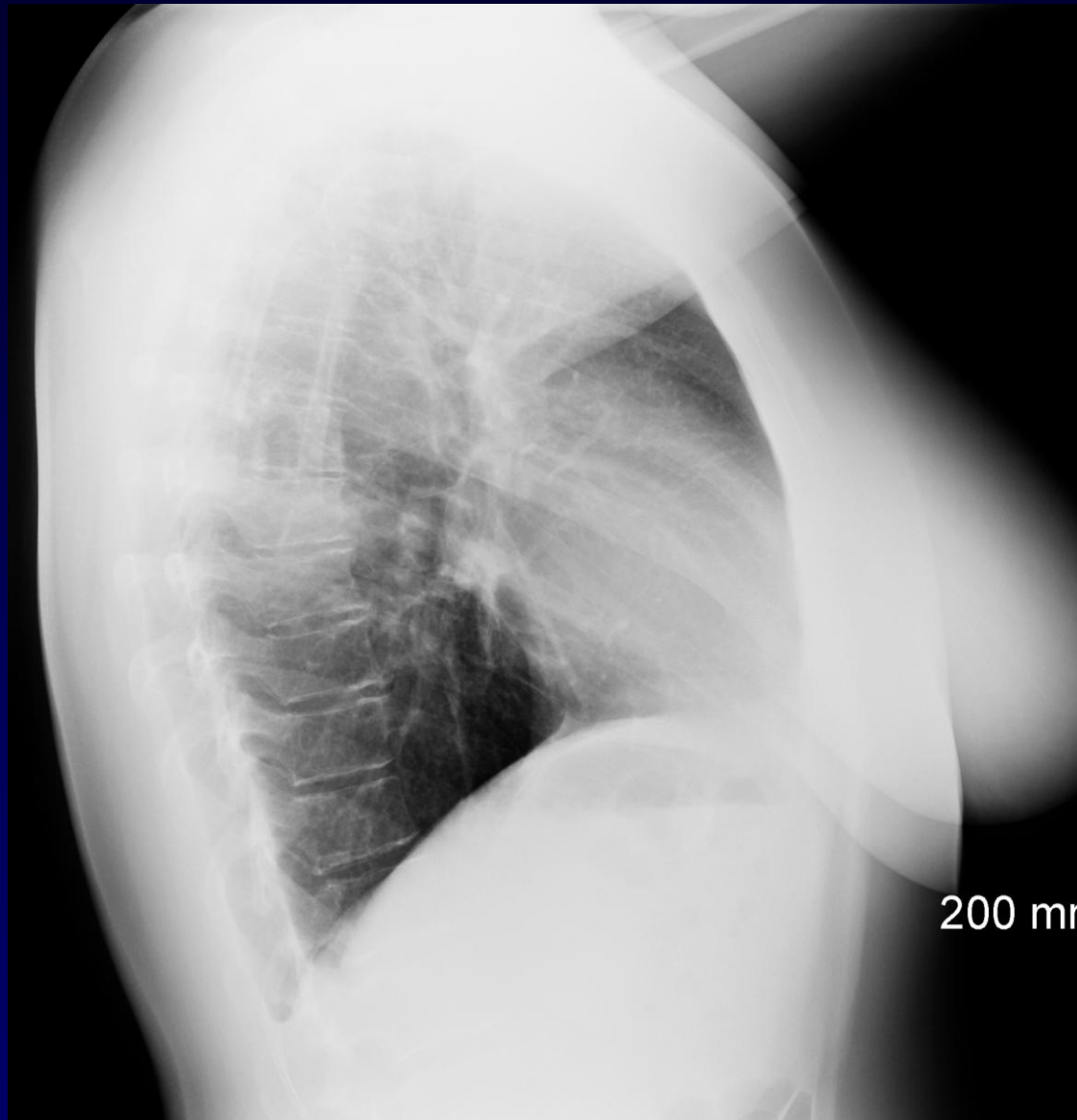

200 mm

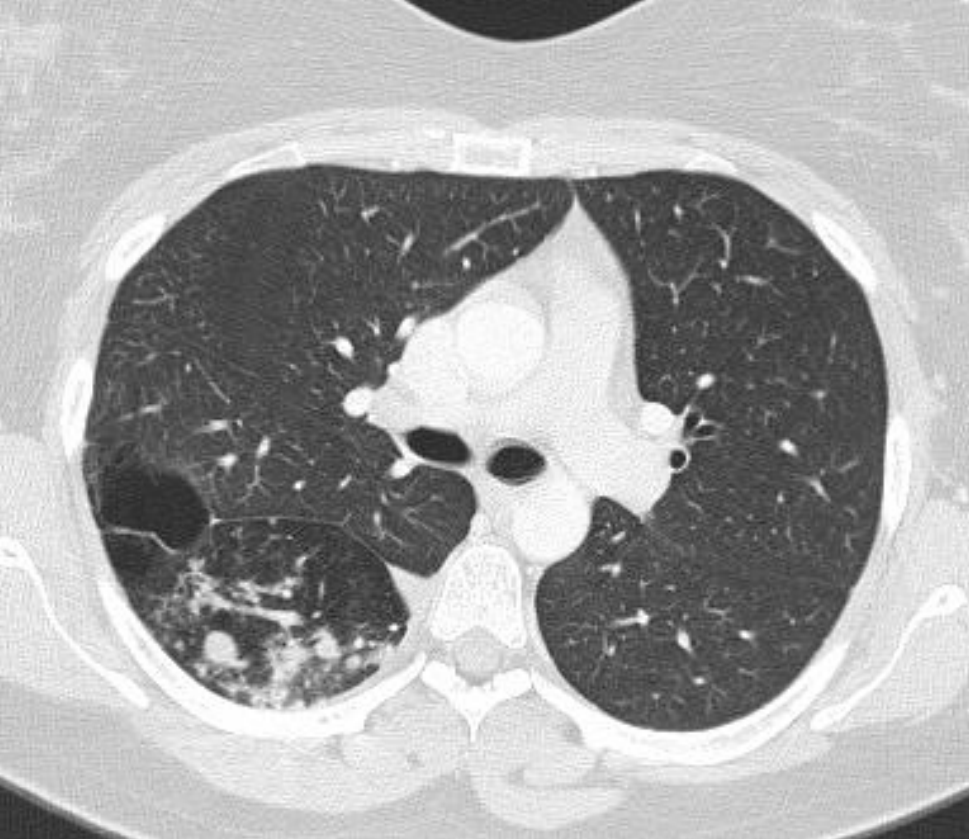

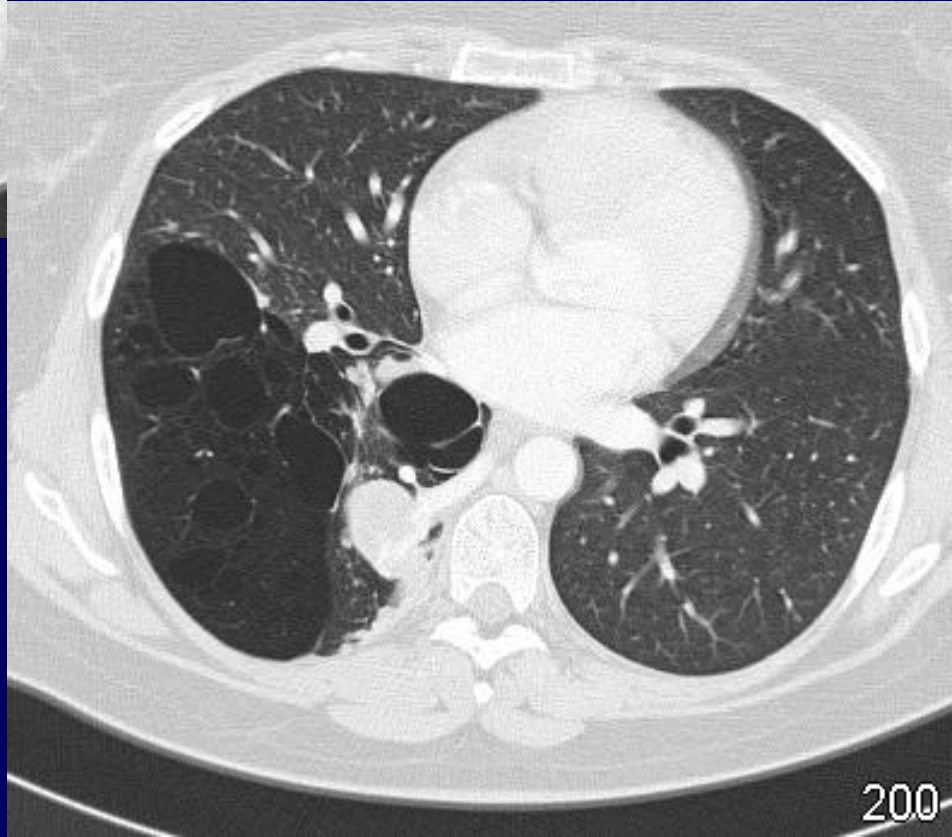

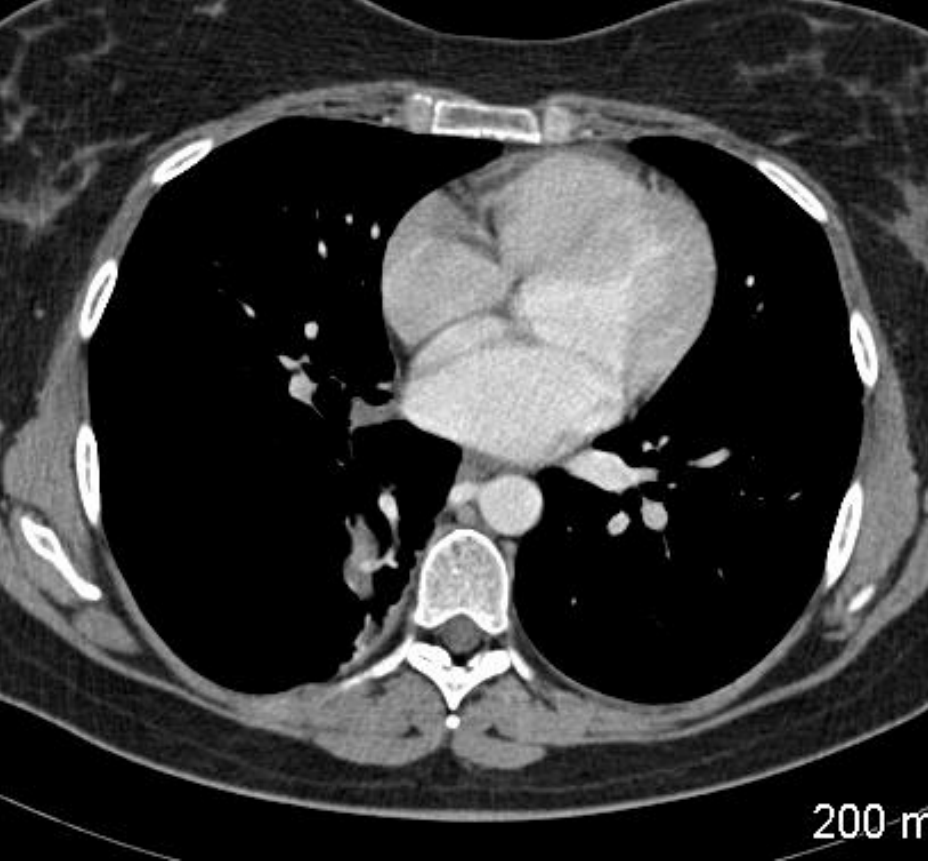

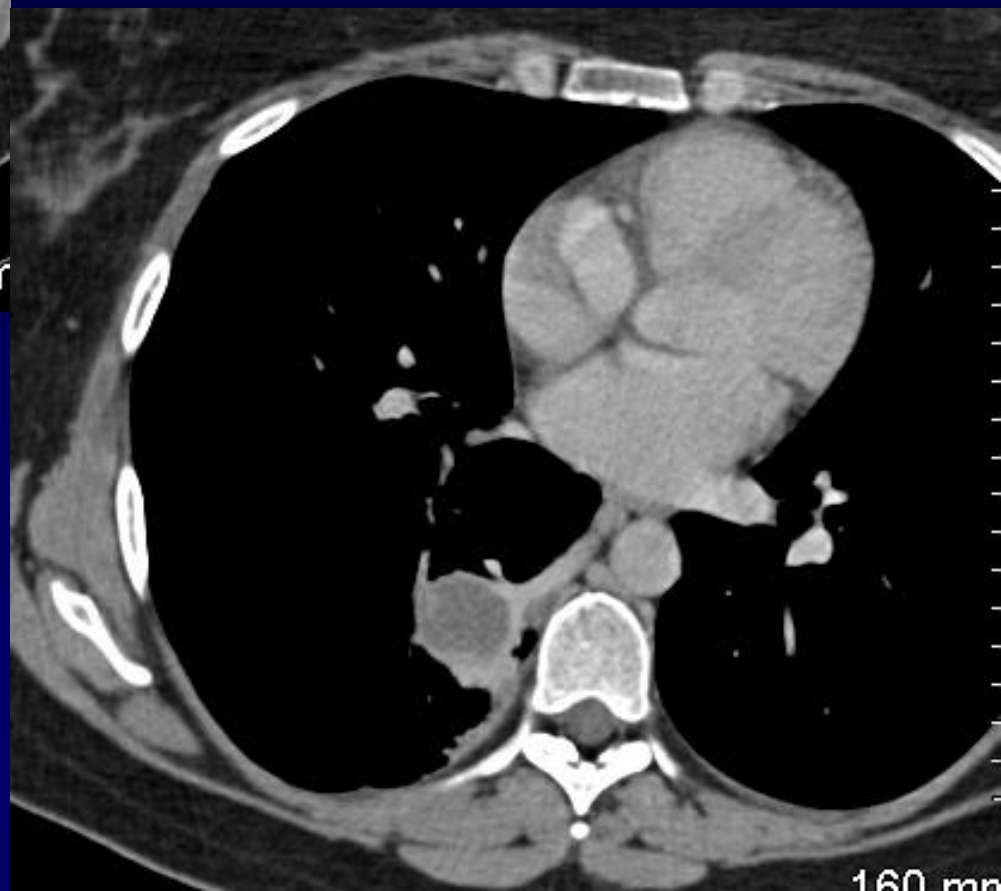

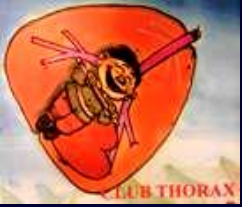

Faute de RT d'Août : le MPR frontal

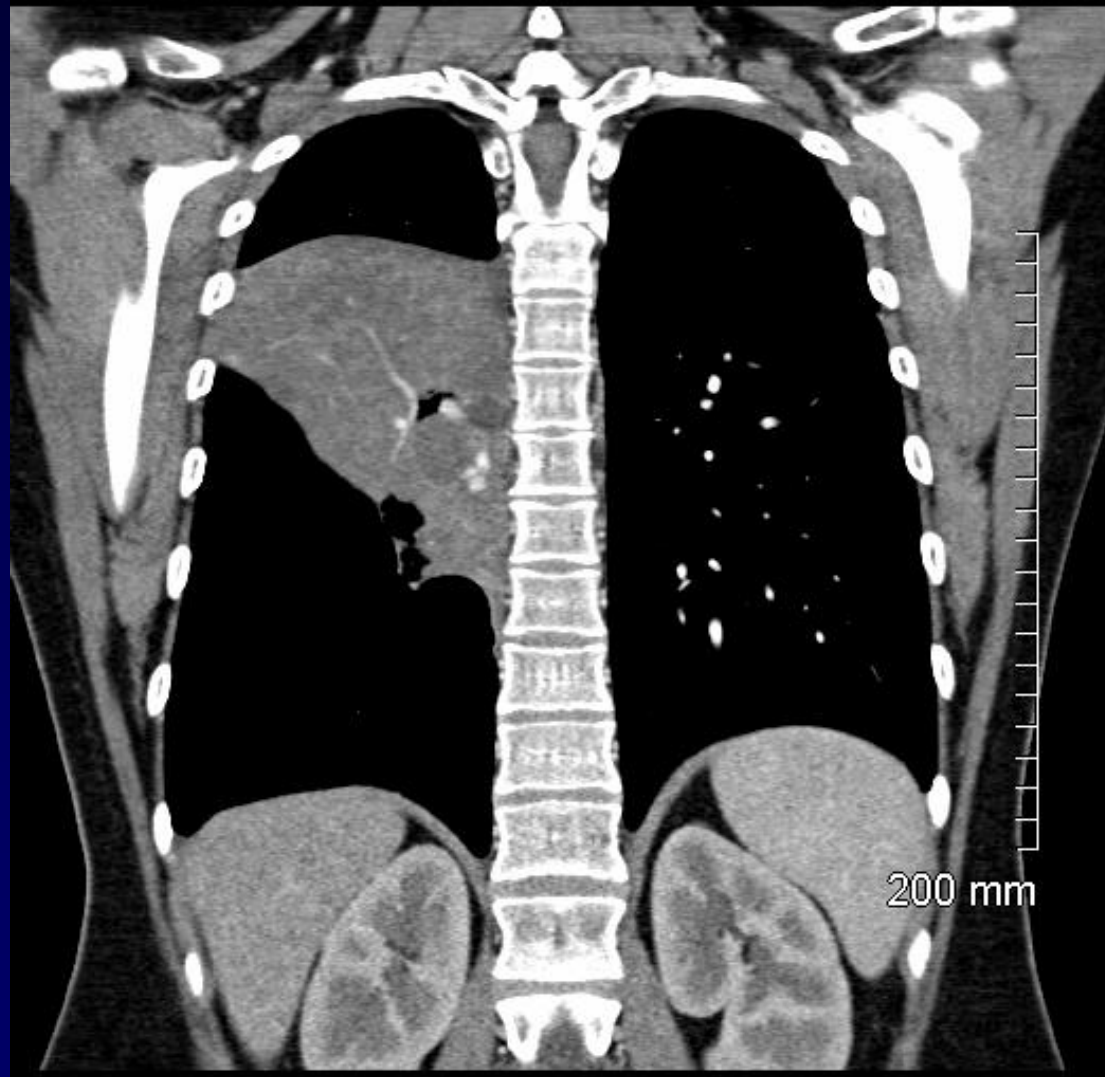

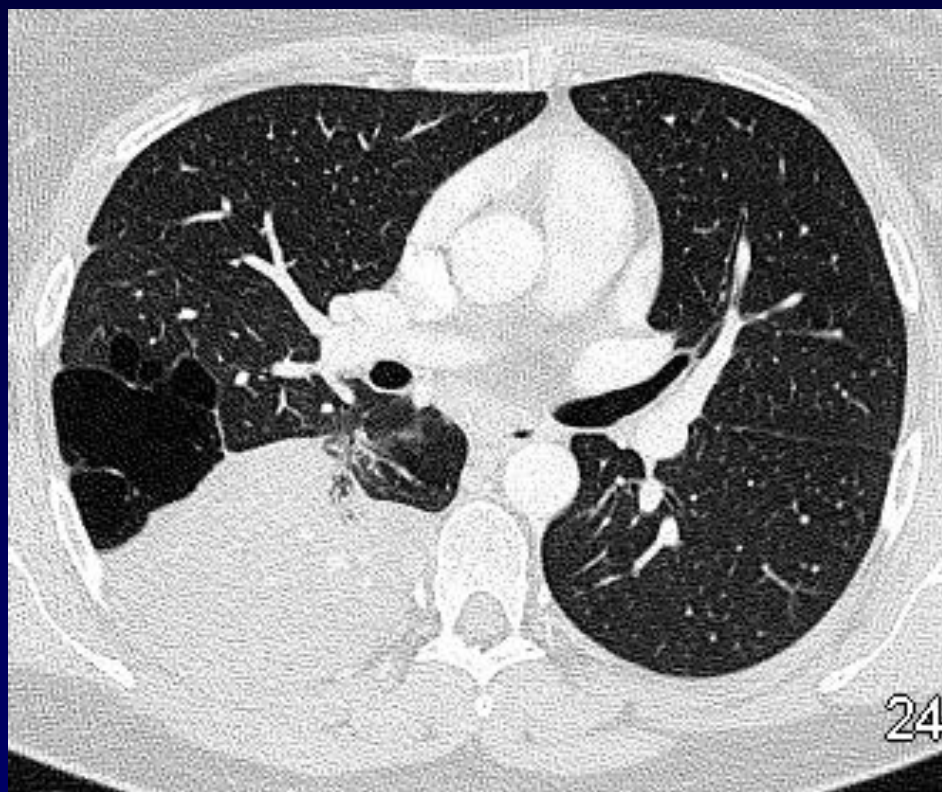

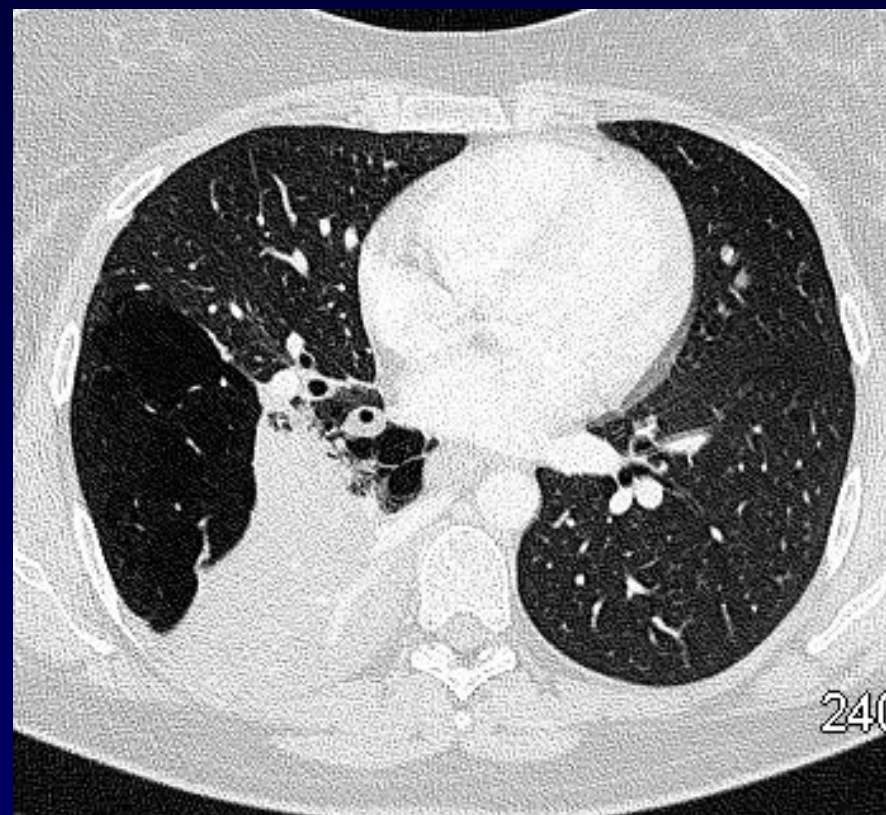

C' était « rempli » ++ en Aout

Diagnostic ?





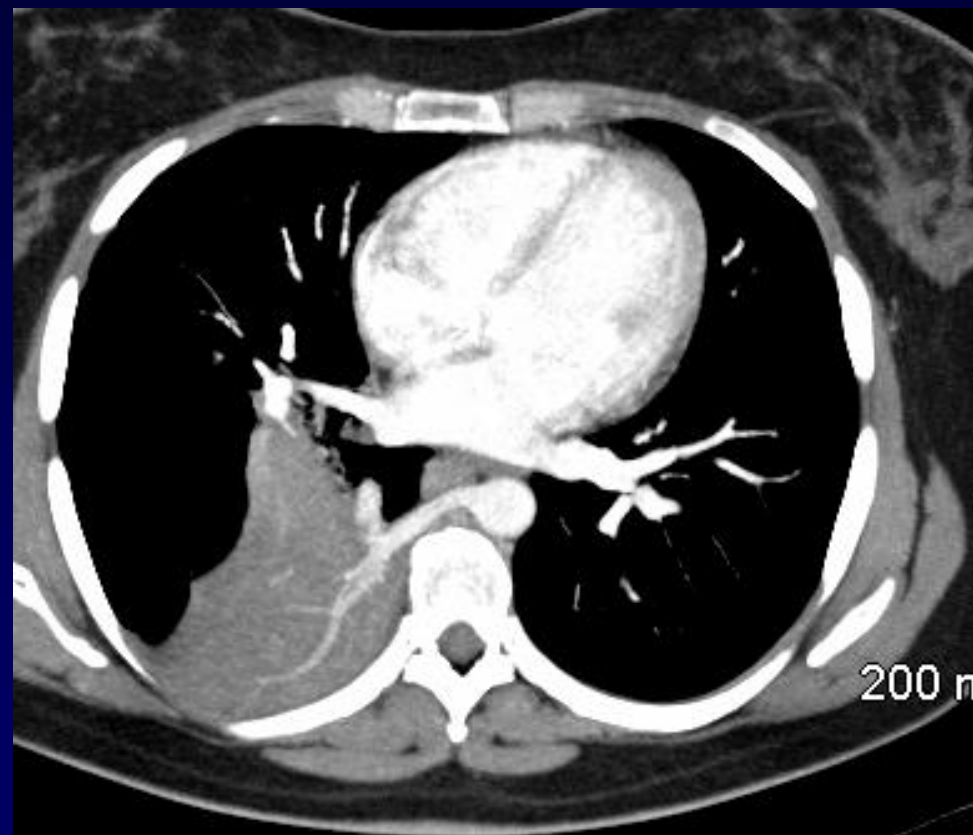

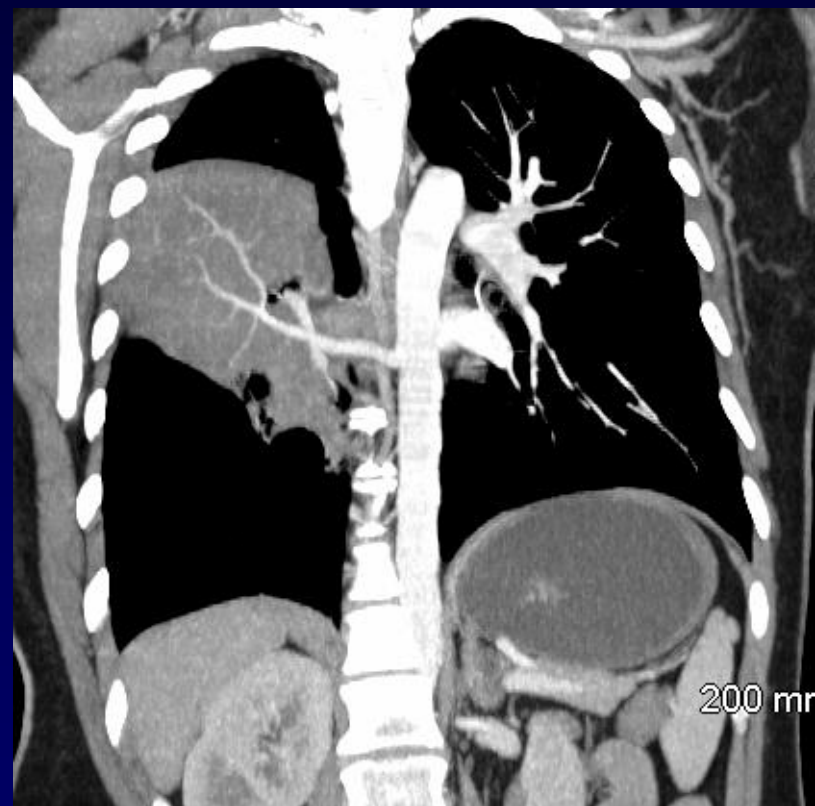

Déjà : l' artère séquestrante ! (était là)





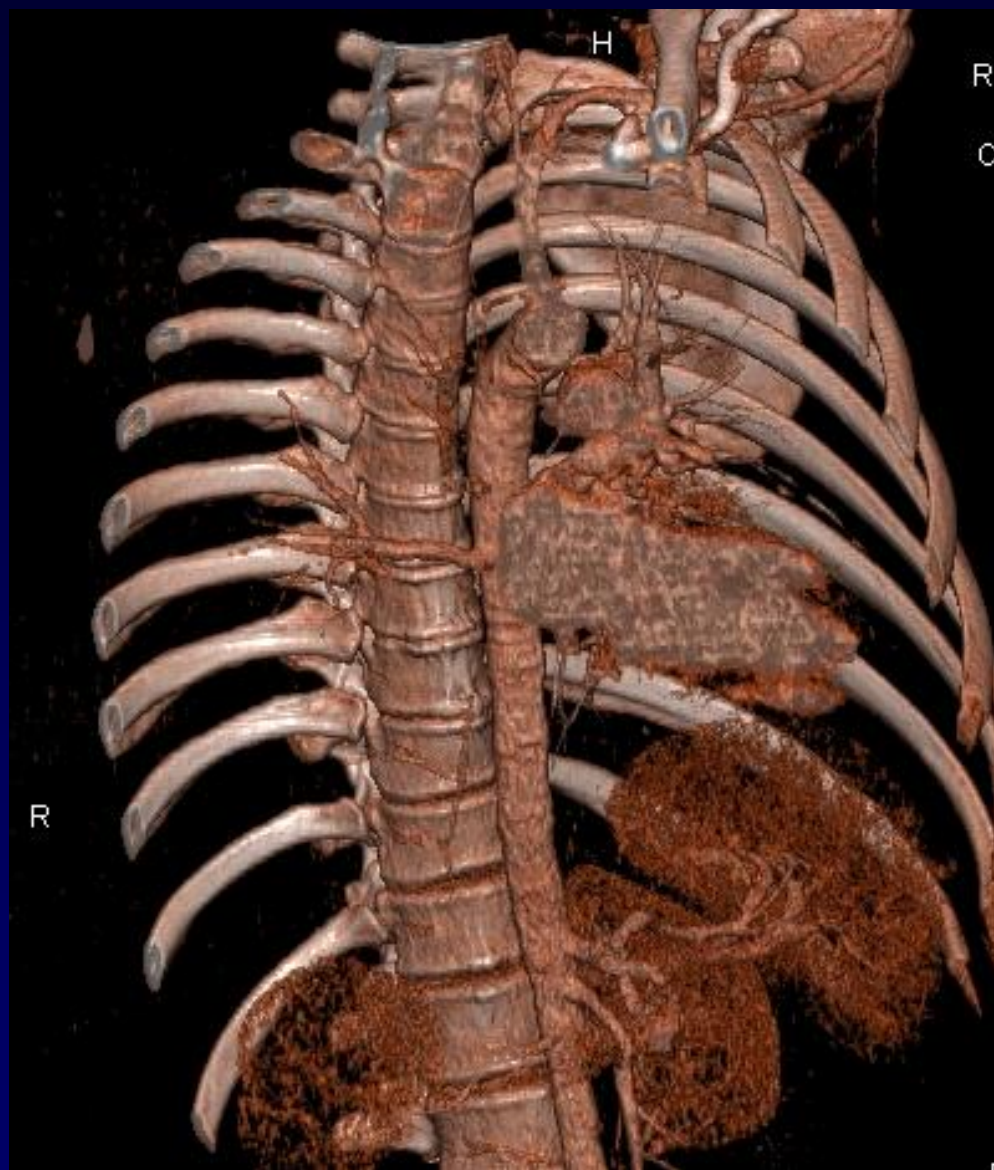

Diagnostic

SEQUESTRATION compliquée

Avec malformation adénomatoïde kystique ?



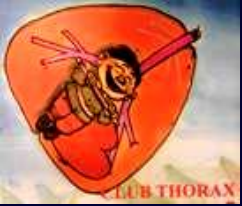

TRAITEMENT ?

Proposer VASO – OCCLUSION

(Plug car artère de gros calibre)

Avant CHIRURGIE d' exérèse